The Human Skeleton



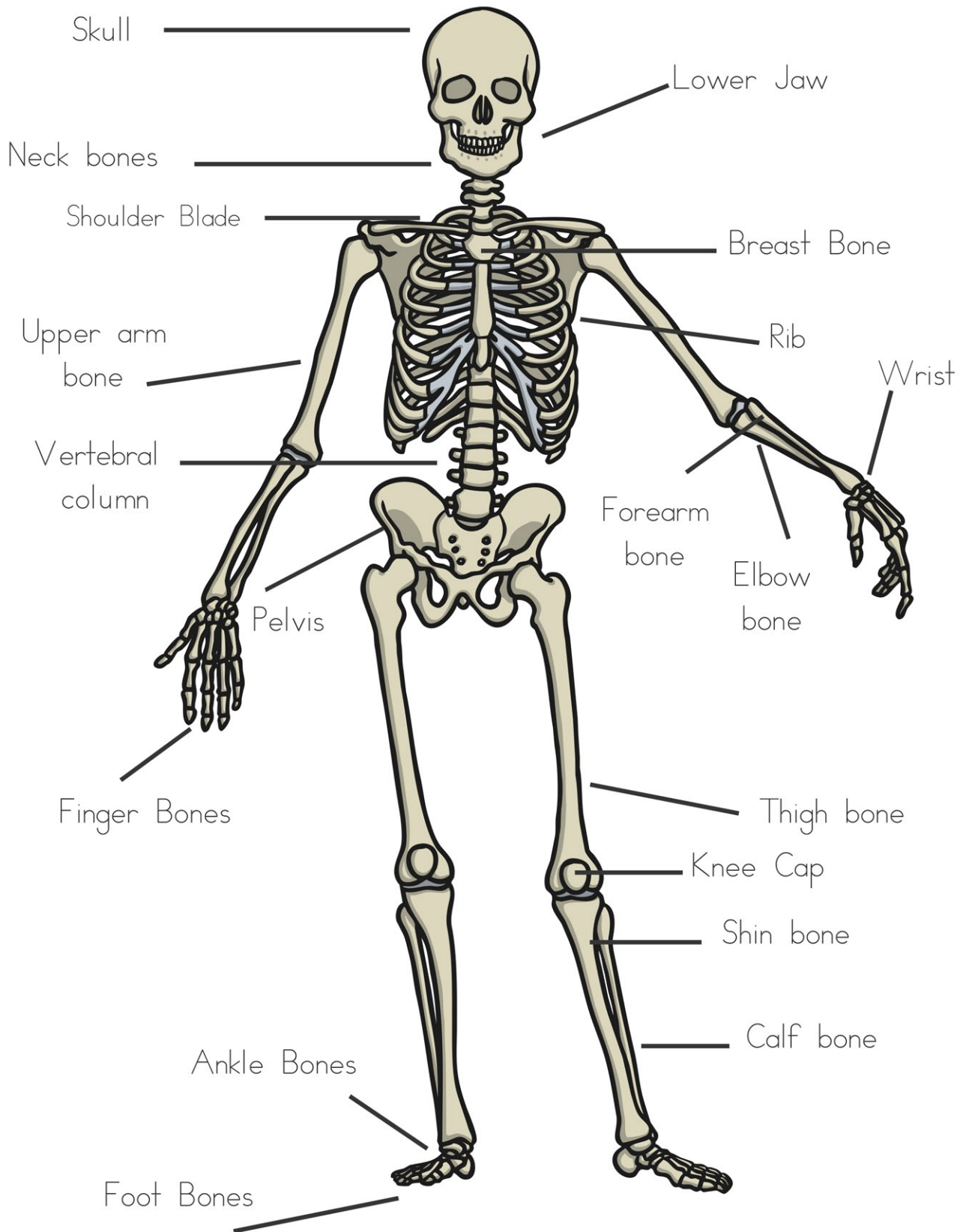

The Human Skeleton



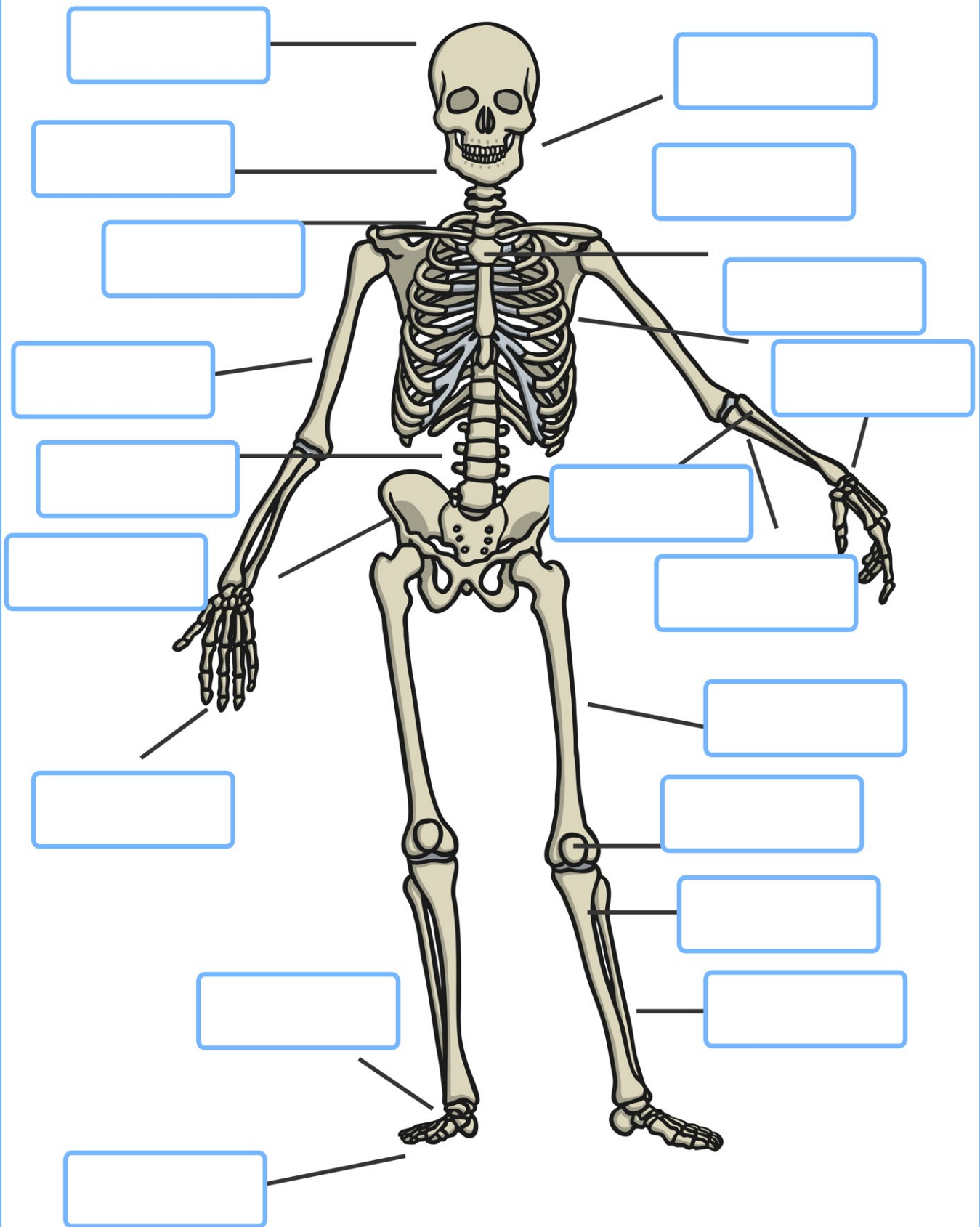

The Human Skeleton

Skull

Breast Bone

Neck Vertebra

Rib

Shoulder Blade

Forearm bone

Upper arm bone

Elbow bone

Vertebral column

Wrist

Pelvis

Thigh bone

Finger Bones

Knee Cap

Ankle Bones

Shin bone

Foot Bones

Calf bone

Lower Jaw